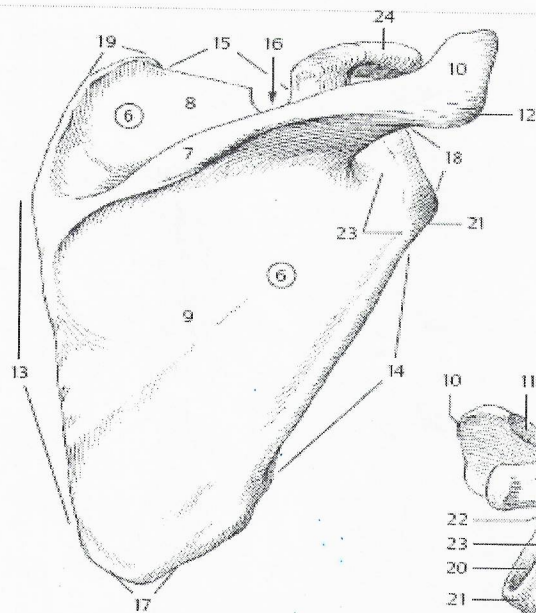
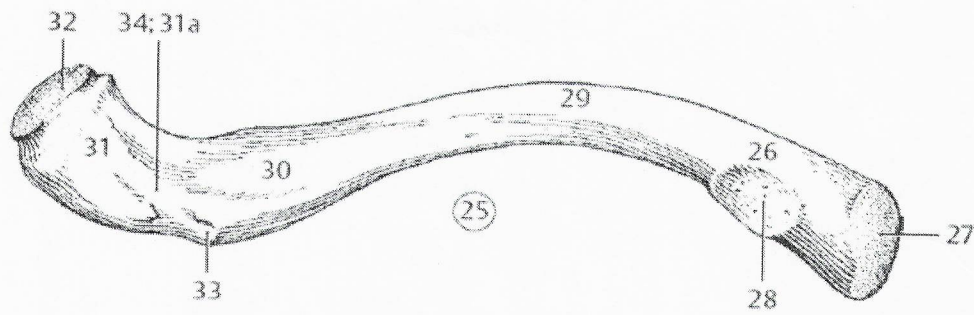
A Right scapula, posterior view

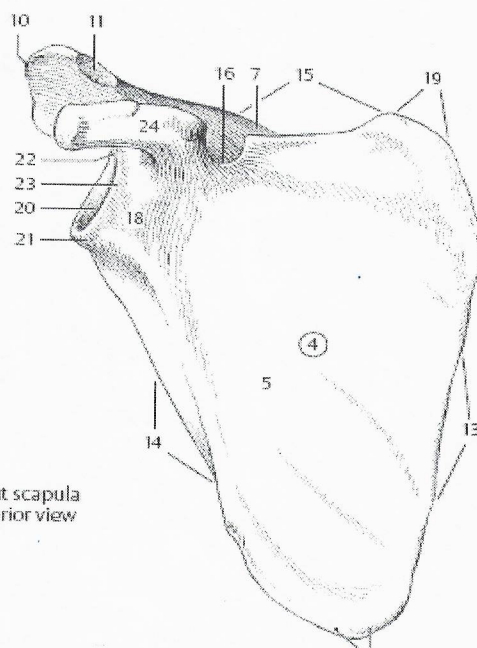

B Right scapula, anterior view



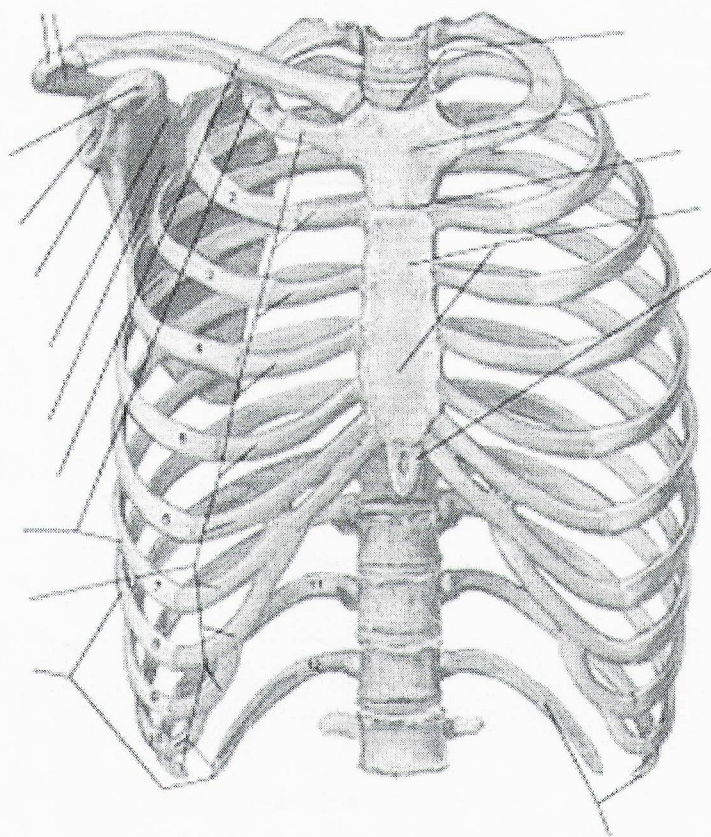

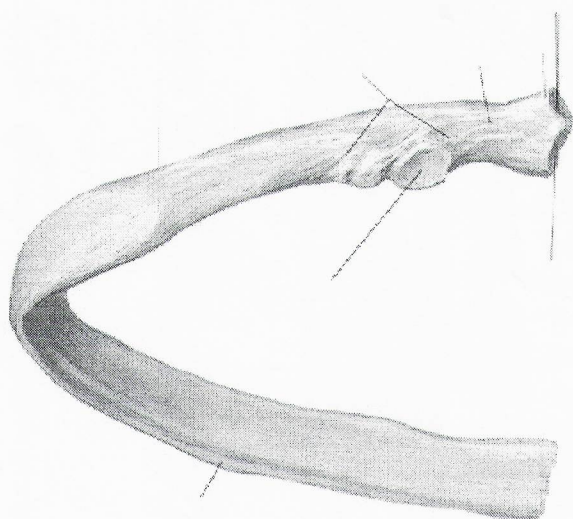

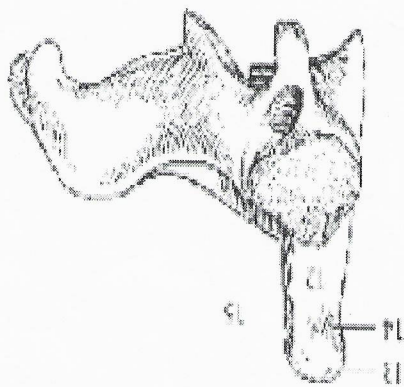

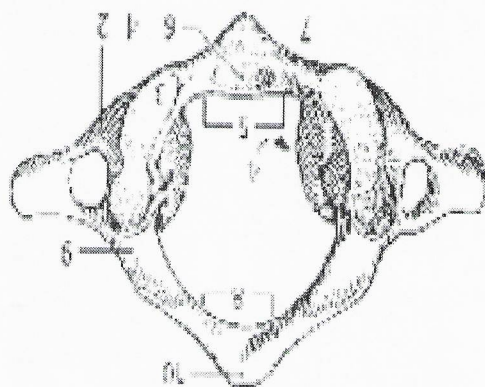

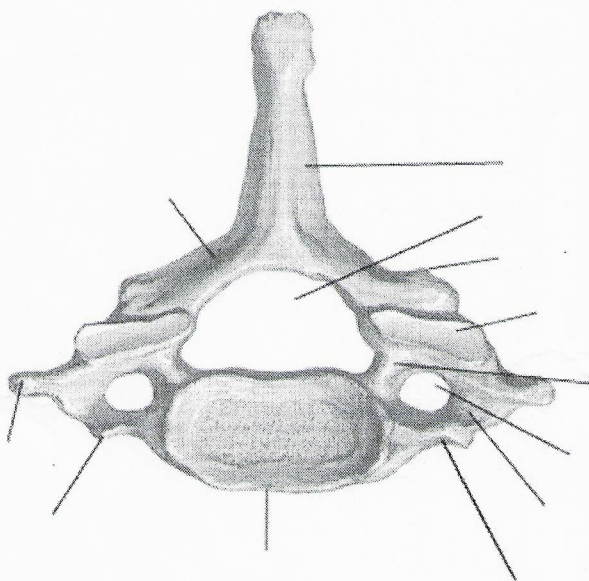

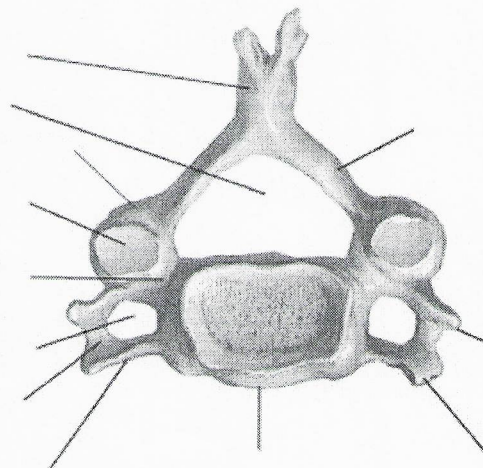

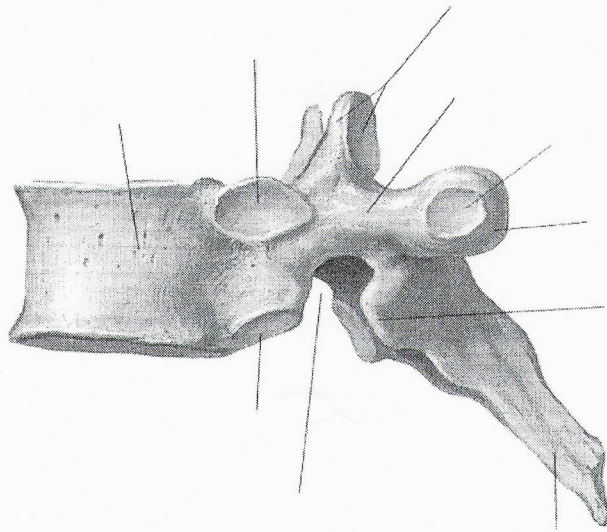

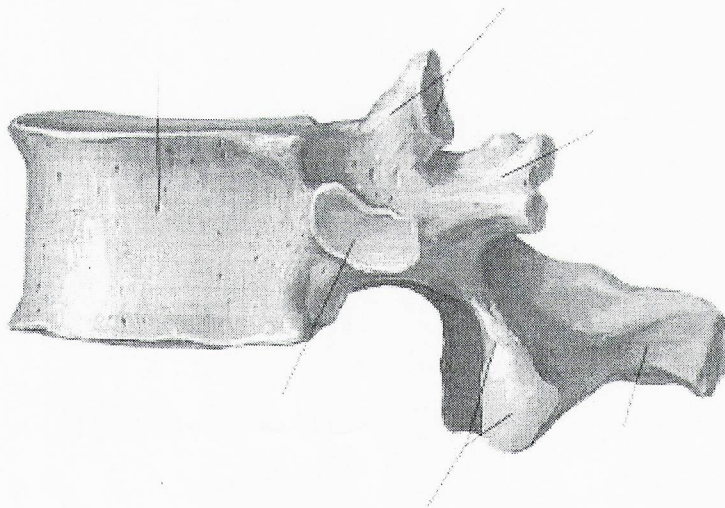

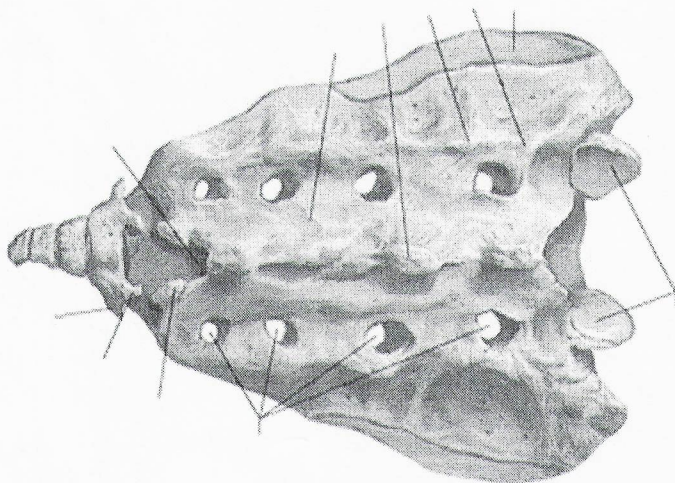

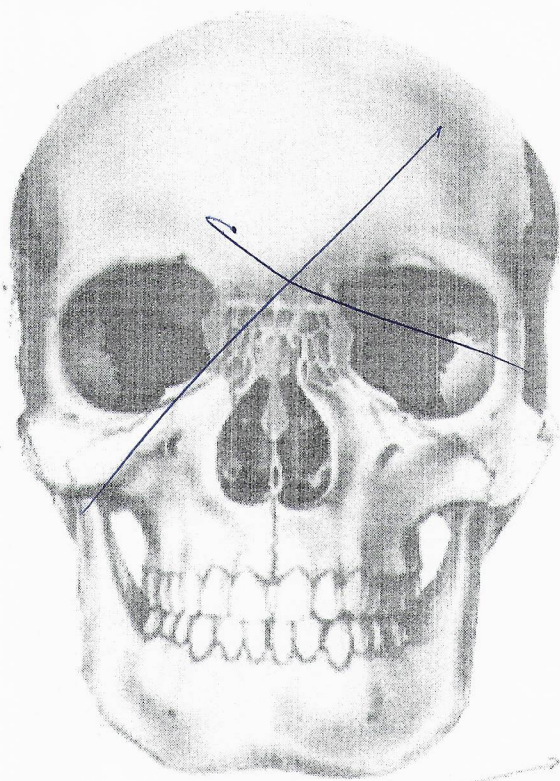

خط
الخط
الخط

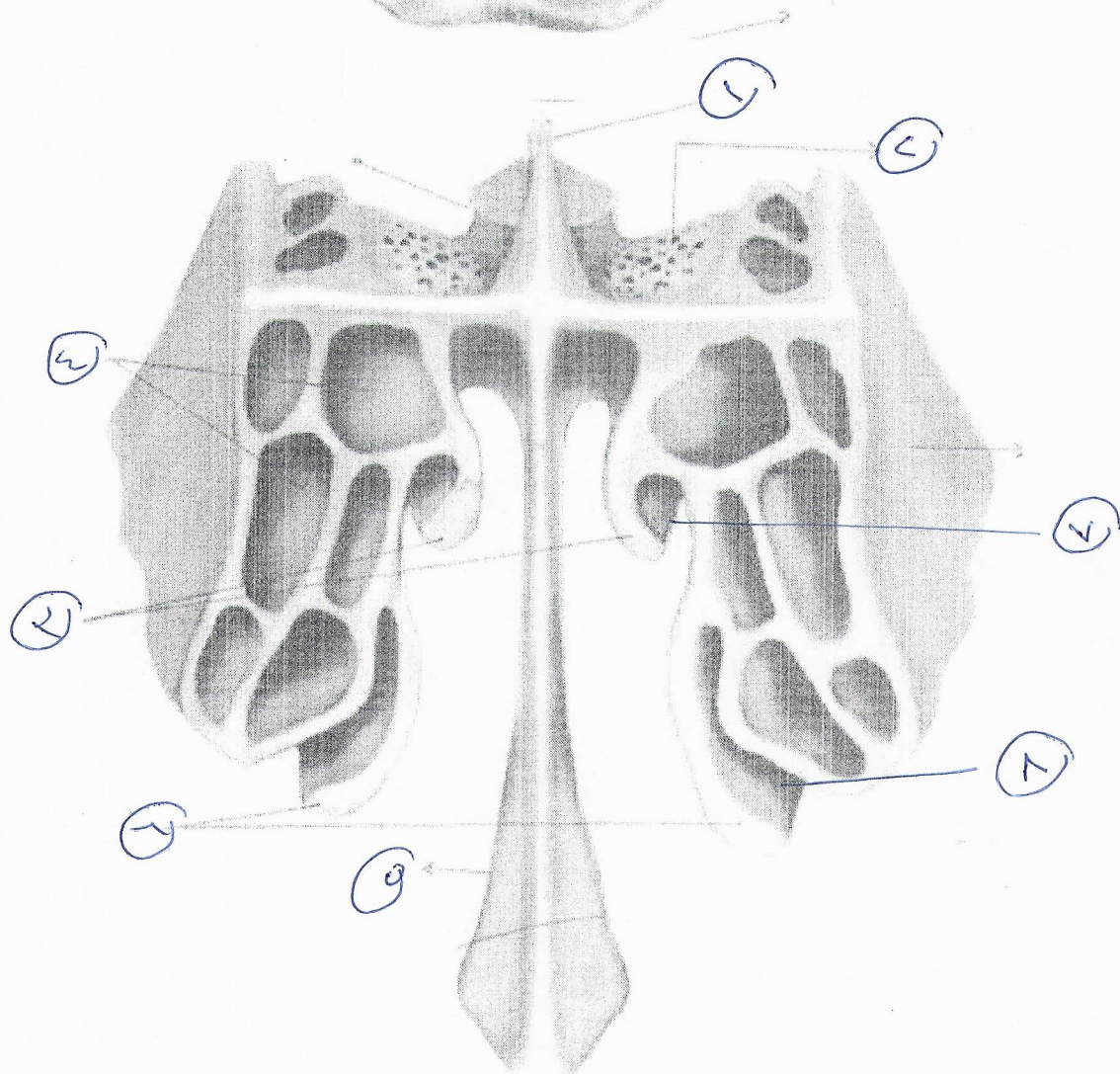

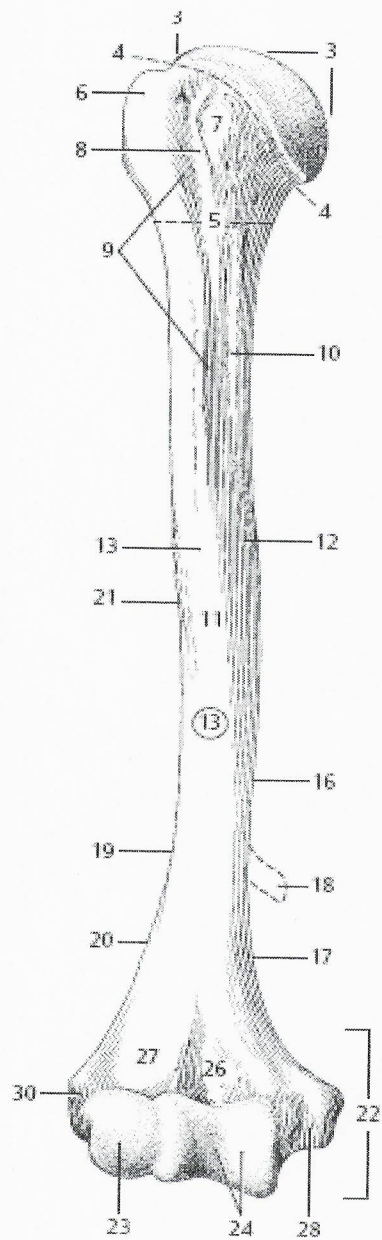

A Right humerus, anterior view



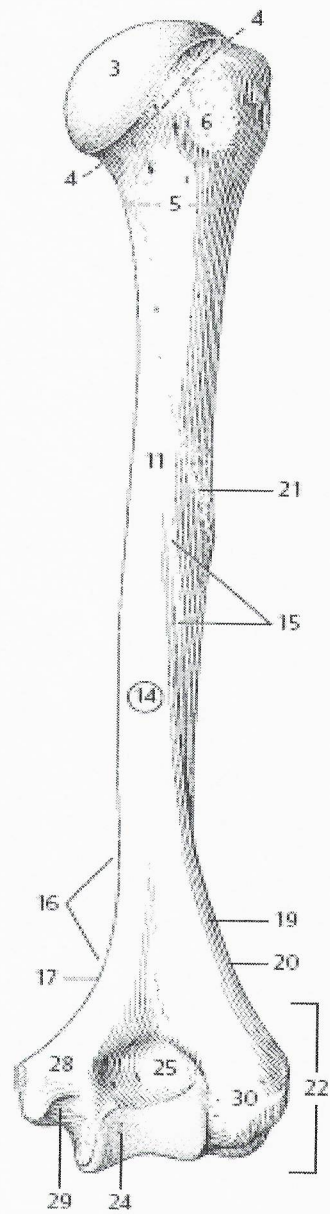

B Right humerus, posterior view



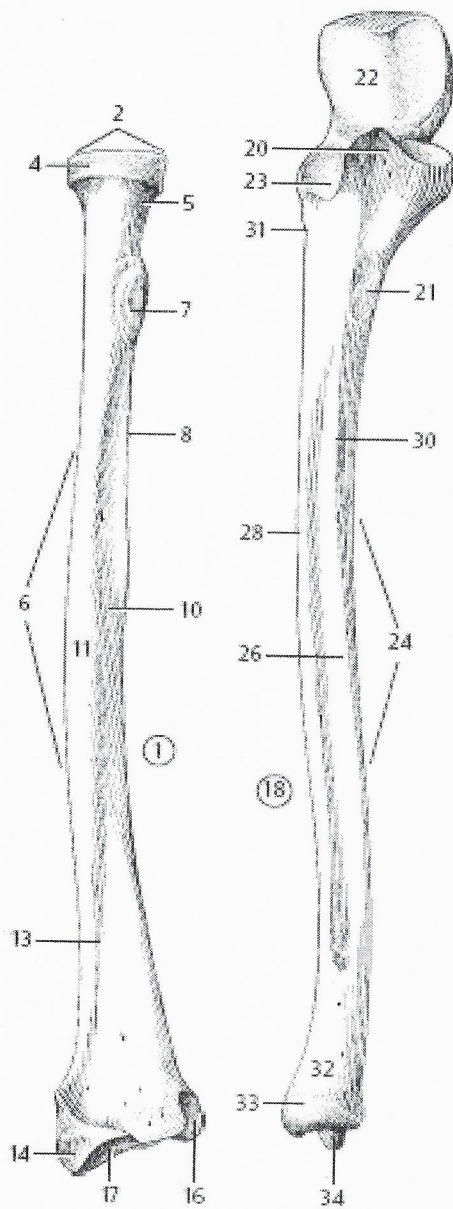

A Right radius and ulna, anterior view



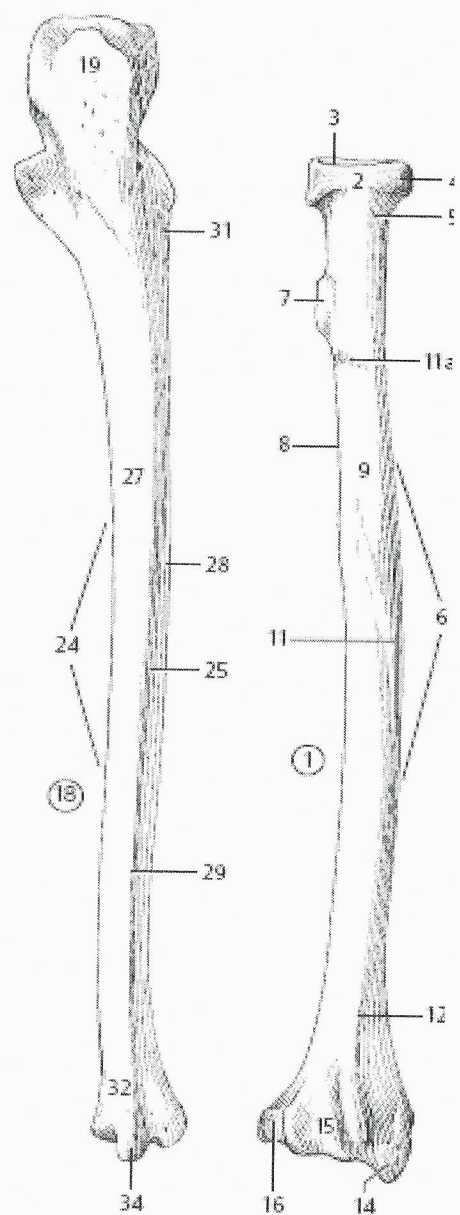

B Right ulna and radius, posterior view

٣ - عظام اليد : عددها ٢٧ عظما تتوزع إلى ٨ عظام في الرسغ و ٥ أمشاط و ١٤ عظما تشكل السلاميات.

تتوزع عظام رسغ اليد إلى صف علوي و آخر سفلي .

الصف العلوي : يتمفصل مع عظمي الساعد و يضم:

العظم الزورقي . العظم الهلالي . العظم الهرمي . العظم الحمصي

الصف السفلي : يتمفصل مع الأمشاط و يضم:

عظم المربع . عظم المربعي . عظم الكبير . عظم الكلابي .



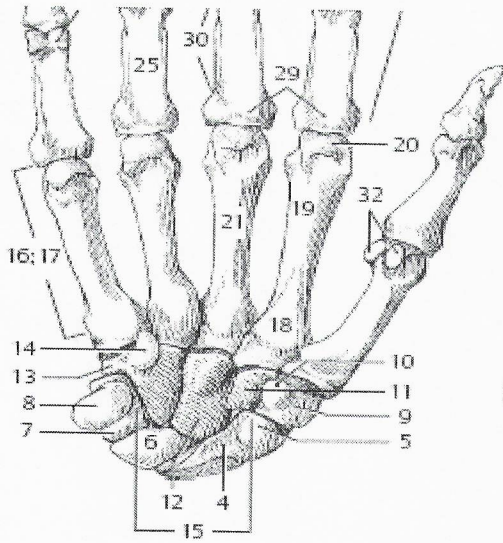

A Skeleton of right hand from palmar side



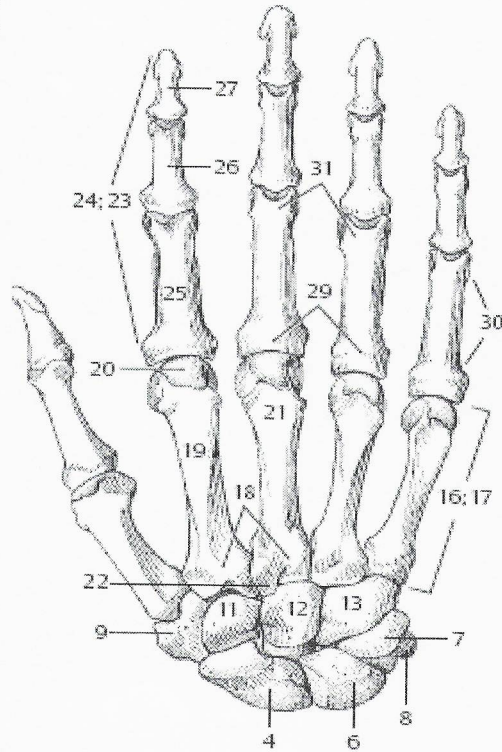

B Skeleton of right hand from dorsal side



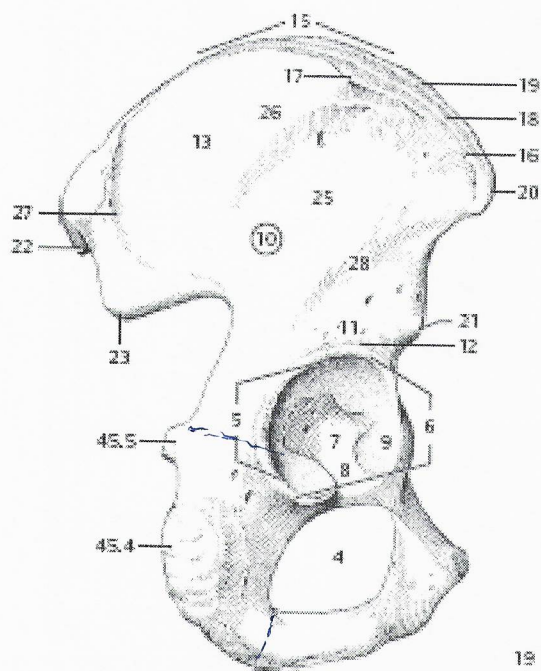

A Right hip bone, lateral view



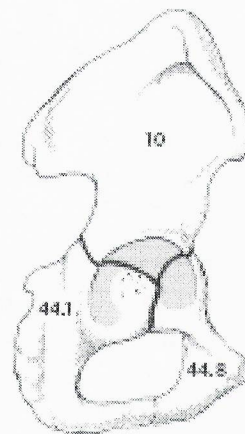

B Epiphyseal plates in the hip bone of an adolescent

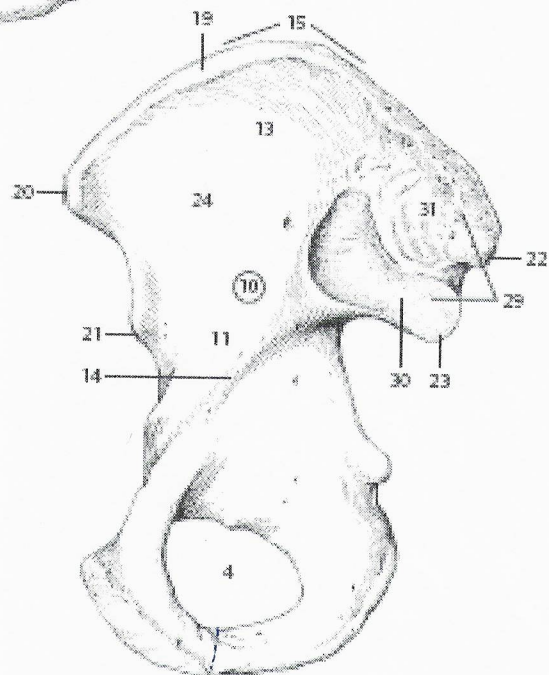

C Right hip bone, medial view

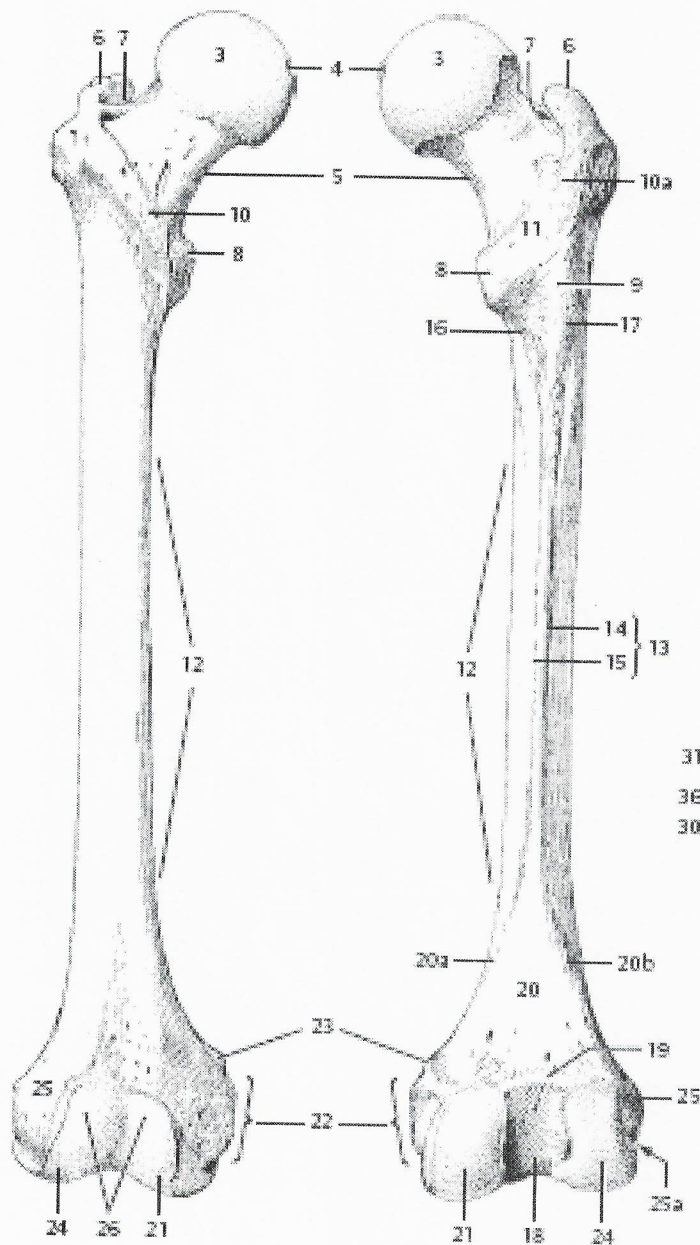

A Right femur, anterior view

B Right femur, posterior view



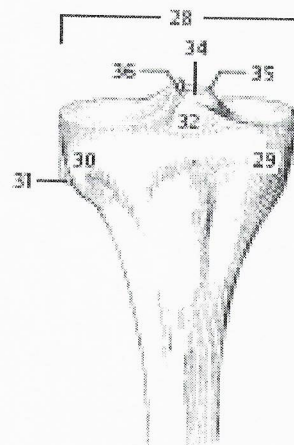

C Head of right tibia, anterior view



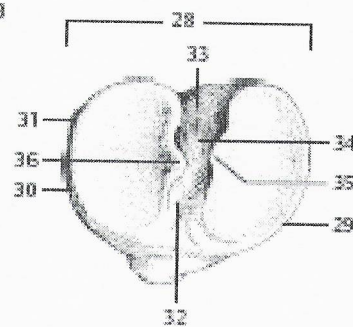

D Head of right tibia, superior view



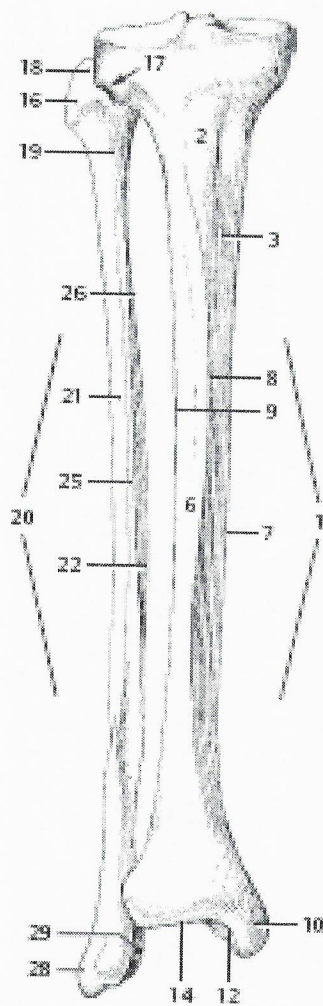

A Right tibia and fibula, anterior view



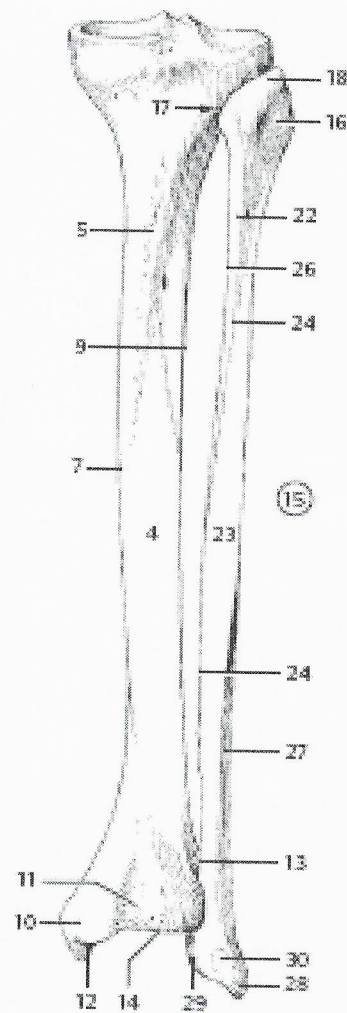

B Right tibia and fibula, posterior view



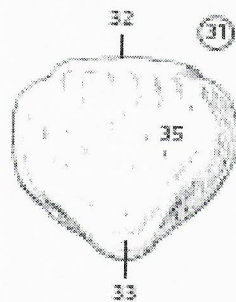

C Patella, anterior view

